UC San Diego Health



Background

- Chicken pox, or primary varicella, is a contagious illness caused by varicella zoster virus (VZV), resulting in a pruritic rash among other symptoms.
- Before vaccination was available, 4 million people contracted chicken pox each year in the US, resulting in 10,000+ hospitalizations and hundreds of deaths.
- Vaccination has significantly reduced chicken pox infections, although vaccinated patients are still at risk to develop herpes zoster infections and, rarely, breakthrough primary varicella infections.

Patient Presentation

- A 39-year-old man with no medical history presented with one week of progressive diffuse pruritic rash with no pain, subjective fevers, and fatigue. He received all childhood vaccinations including chicken pox (confirmed by family).
- **Physical exam** was notable for maculopapular rash with central hemorrhagic crust on his face, trunk, back, and extremities, with one pustule on his right thigh.
- Labs including CBC, CMP, TSH, and ESR/CRP were within normal limits and blood cultures showed no growth at 48 hours. HIV and RPR were negative. VZV PCR of **lesions was positive.** HSV PCR and Monkeypox PCR of lesions were negative.

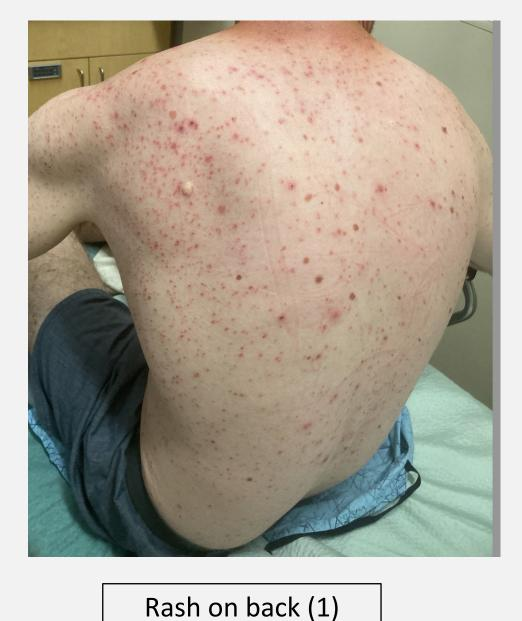

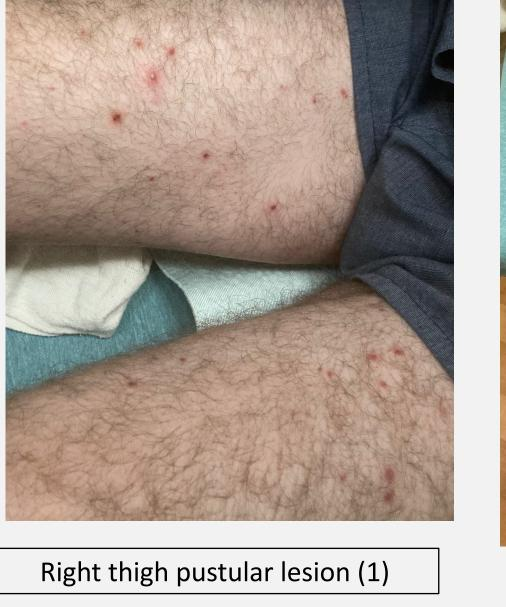

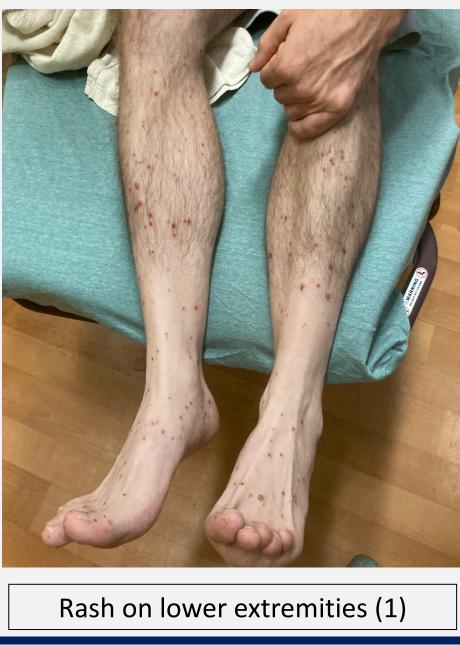

Clinical Course

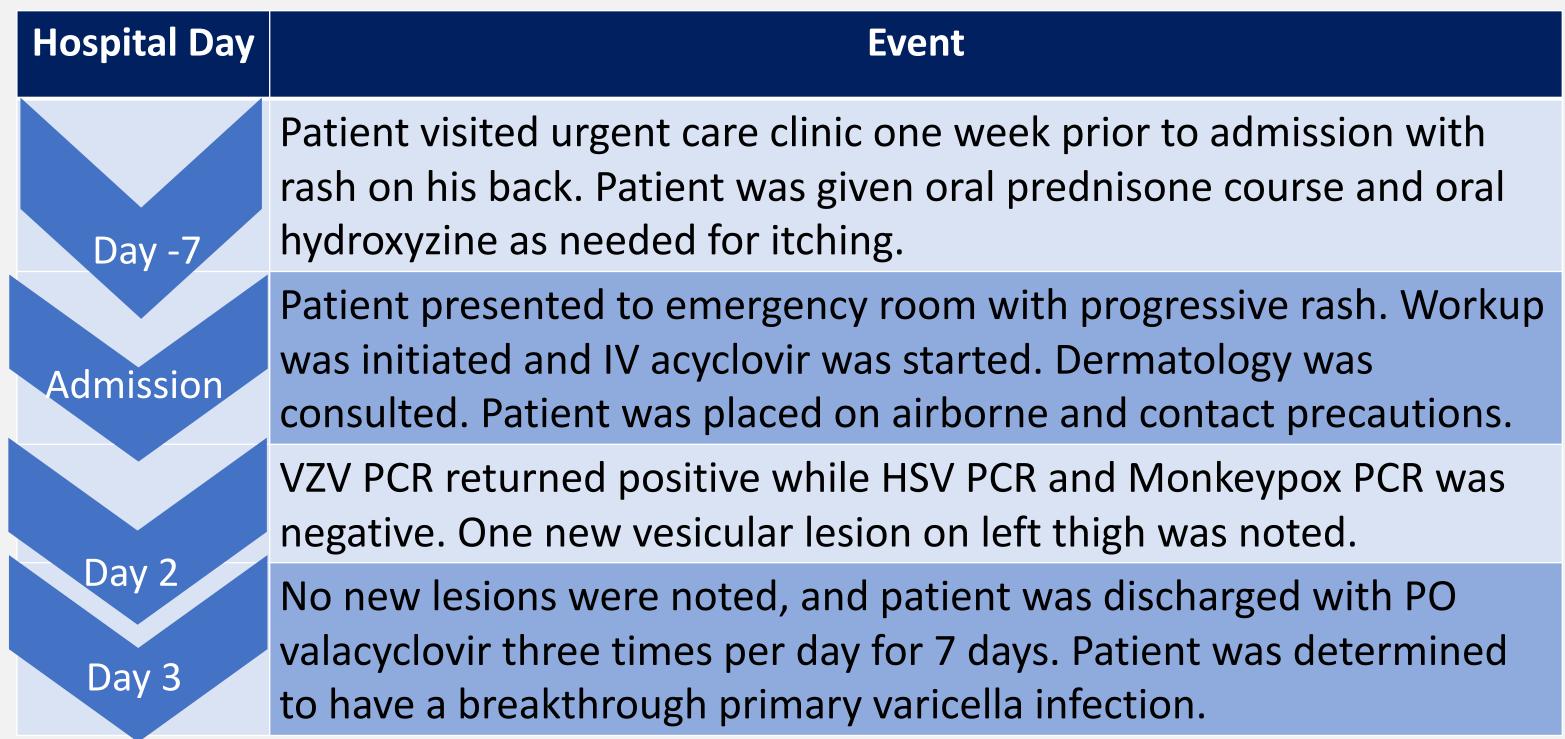

Don't Be A Chicken: Uncovering A Rare Case of Breakthrough **Chicken Pox**

Natalie Colaneri MD^{*},¹ Sarah Shakir BA,¹ and Vineet Gupta MD, FACP, SFHM¹

¹ Department of Internal Medicine, University of California San Diego, San Diego, CA, 92122

Chickenpox Overview

- and respiratory secretions.
- Patients typically develop a pruritic maculopapular rash with vesicles/pustules face, then spread to extremities and sometimes the mouth and genitals.
- Some will have systemic symptoms including fever, myalgias, fatigue, and/or respiratory symptoms. Illness typically lasts 7-10 days.

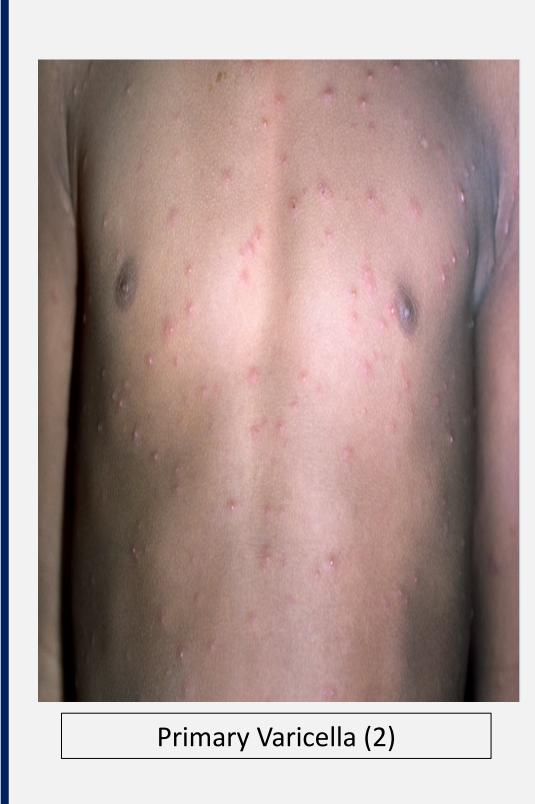

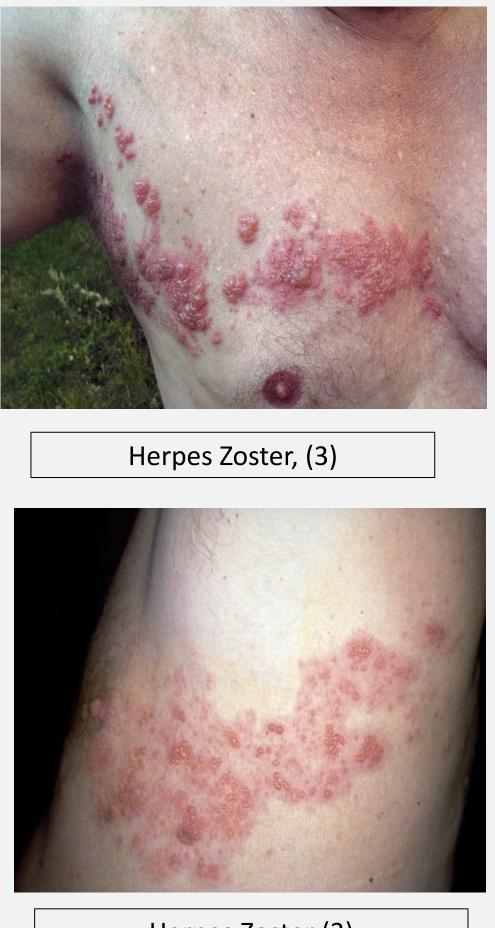

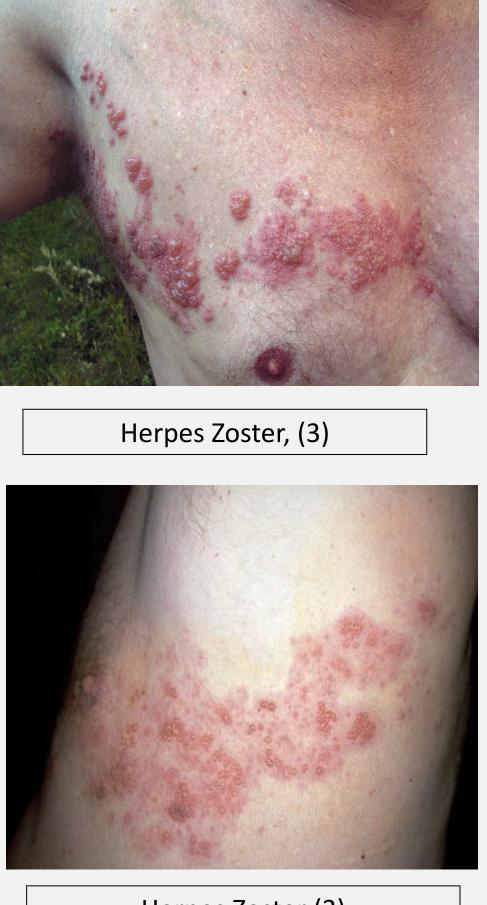

Herpes Zoster (3)

Chickenpox Vaccinations

- CDC recommends two doses of chickenpox vaccine for children and adults who have never had chickenpox and were never vaccinated. The recommended schedule is one at age 12-15 months and one at age 4-6 years.
- The two vaccines offered, Varivax and Proquad, are mediated immune responses. The duration of protection is unknown.

One dose

- Effectiveness
- any form of varicella
- Almost 100% effective at preventing severe varicella
- occurred in people who had received 1 dose vaccinations.

Chicken pox is spread through direct contact with a rash or bodily fluid, surfaces,

that scab over to form crusted lesions. The rash may start on the chest, back, or

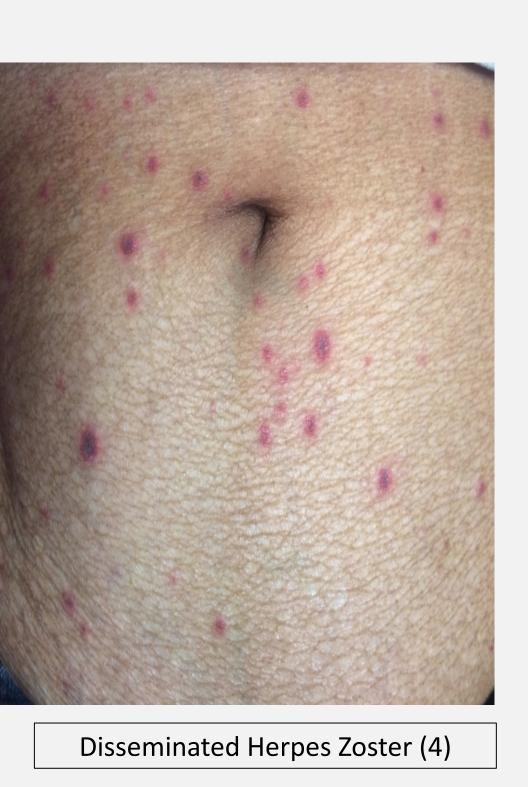

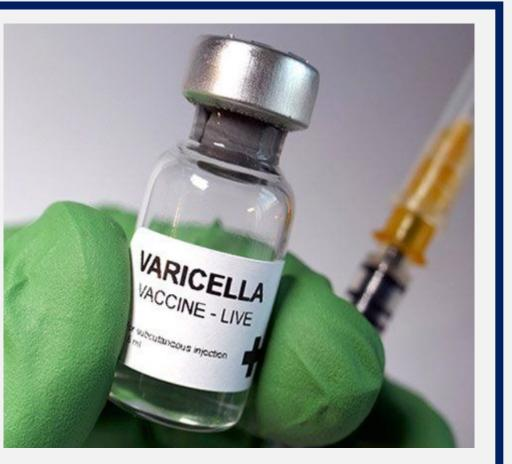

live attenuated varicella-zoster vaccines, which induce both humoral and cell-

82% effective at preventing

Two doses

92% effective ay preventing any form of varicella Almost 100% effective at preventing severe varicella

A systemic review of breakthrough infections involving 34 published articles found only <u>60 cases</u> of severe breakthrough infections with disseminated rash and involving organs other than skin. The majority of all breakthrough infections

Primary Varicella (Chicken Pox)

- Etiology: VZV (DN
- Breakthrough vari infection with VZV vaccinated person days after vaccinat appearing with les lesions.
- Appearance: vesic morph into scabs chest/trunk and s over body. Typical
- **Complications:** sl pneumonia, and e
- Treatment: No rou treatment for chil 12. Immunocompe at high risk for con receive oral thera or acyclovir). Indiv complications rece acyclovir.

Discussion

- than a rash with under 50 lesions.

Learning Points

- of breakthrough infections.
- infections.

References

ous-diseases/vaccines/disseminated-herpes-zoster-infection e varicella in persons vaccinated with varicella vaccine (breakthrough varicella): a systematic literature review. Expert Rev Vaccines. 201 10.1080/14760584.2017.1294069. Epub 2017 Feb 28. PMID: 28276305; PMCID: PMC5544348





Primary Varicella vs. Herpes Zoster

It requires clinical reasoning to differentiate between primary varicella and herpes zoster as both lesions will test positive for VZV PCR.

Herpes Zoster (Shingles)

lA virus)	• Etiology: reactivation of VZV. After a
icella is an	person acquires VZV, it can remain
/ in a	hidden in the dorsal root of spinal
more than 42	nerves which can reactivate years
tion, typically	later into herpes zoster.
ss than 50	• Appearance: vesicles which morph
	into scabs typically in dermatomal
	distribution. Often with pain.
cles which	Disseminated zoster can occur in
starting in	
preading all	immunocompromised patients.
lly not painful.	Complications: post-herpetic
kin infections,	neuralgia, herpes zoster
encephalitis.	ophthalmicus, Ramsay Hunt
incephantis.	syndrome, encephalitis
utine	
dren under age	Treatment: Oral therapy (valacyclovir
etent patients	or acyclovir) for all patients within
nplications	72 hours of symptoms. Patients who
py (valacyclovir	are high risk receive oral therapy
/iduals with	after 72 hours of symptoms. Patients
eive IV	with high risk for dissemination
	should receive IV acyclovir.

This is a rare case of severe breakthrough primary varicella in an adult.

Our differential included breakthrough primary varicella, disseminated zoster, HSV, monkeypox, syphilis, and drug rash. Lesions were positive for VZV PCR which narrowed the case to primary varicella and herpes zoster.

Given the diffuse rash in an immunocompetent individual with pruritis and no pain, we determined our patient had breakthrough primary varicella. This is atypical given our patient had a disseminated rash rather

This case highlights the importance of keeping a broad differential and shows how vaccinations do not always fully prevent disease.

1. Explore effectiveness of chicken pox vaccinations and the possibility

2. Understand differences between primary varicella and herpes zoster